



U.S. National Library of Medicine  
National Center for Biotechnology Information

**NLM Citation:** Pfindner EG, Lucky AW. Dystrophic Epidermolysis Bullosa. 2006 Aug 21 [Updated 2018 Sep 13]. In: Adam MP, Feldman J, Mirzaa GM, et al., editors. GeneReviews® [Internet]. Seattle (WA): University of Washington, Seattle; 1993-2024.  
**Bookshelf URL:** <https://www.ncbi.nlm.nih.gov/books/>



## Dystrophic Epidermolysis Bullosa

Synonyms: DEB, Epidermolysis Bullosa Dystrophica

Ellen G Pfindner, PhD<sup>1</sup> and Anne W Lucky, MD<sup>2</sup>

Created: August 21, 2006; Updated: September 13, 2018.

### Summary

#### Clinical characteristics

Dystrophic epidermolysis bullosa (DEB) is a genetic skin disorder affecting skin and nails that usually presents at birth. DEB is divided into two major types depending on inheritance pattern: recessive dystrophic epidermolysis bullosa (RDEB) and dominant dystrophic epidermolysis bullosa (DDEB). Each type is further divided into multiple clinical subtypes. Absence of a known family history of DEB does not preclude the diagnosis.

Clinical findings in severe generalized RDEB include skin fragility manifest by blistering with minimal trauma that heals with milia and scarring. Blistering and erosions affecting the whole body may be present in the neonatal period. Oral involvement may lead to mouth blistering, fusion of the tongue to the floor of the mouth, and progressive diminution of the size of the oral cavity. Esophageal erosions can lead to webs and strictures that can cause severe dysphagia. Consequently, malnutrition and vitamin and mineral deficiency may lead to growth restriction in young children. Corneal erosions can lead to scarring and loss of vision. Blistering of the hands and feet followed by scarring fuses the digits into "mitten" hands and feet, with contractures and pseudosyndactyly. The lifetime risk of aggressive squamous cell carcinoma is higher than 90%.

In contrast, the blistering in the less severe forms of RDEB may be localized to hands, feet, knees, and elbows with or without involvement of flexural areas and the trunk, and without the mutilating scarring seen in severe generalized RDEB.

In DDEB, blistering is often mild and limited to hands, feet, knees, and elbows, but nonetheless heals with scarring. Dystrophic nails, especially toenails, are common and may be the only manifestation of DDEB.

#### Diagnosis/testing

The diagnosis of DEB is established in a proband with characteristic clinical findings and the identification of biallelic pathogenic variants (RDEB) or a heterozygous pathogenic variant (DDEB) in *COL7A1* by molecular

**Author Affiliations:** 1 Director, EBDx Program, GeneDx, Inc, Gaithersburg, Maryland; Email: [ellen@genedx.com](mailto:ellen@genedx.com). 2 Medical Director, Cincinnati Children's Epidermolysis Bullosa Center, Cincinnati Children's Hospital, Cincinnati, Ohio; Email: [anne.lucky@cchmc.org](mailto:anne.lucky@cchmc.org).

Copyright © 1993-2024, University of Washington, Seattle. GeneReviews is a registered trademark of the University of Washington, Seattle. All rights reserved.

genetic testing. The only gene in which pathogenic variants are known to cause DEB is *COL7A1*. If molecular genetic testing is not diagnostic, examination of a skin biopsy with direct immunofluorescence (IF) for specific cutaneous markers and/or electron microscopy (EM) may be necessary for diagnosis.

## Management

*Treatment of manifestations:* New blisters should be lanced, drained, and in most cases dressed with a nonadherent material, covered with padding for stability and protection, and secured with an elastic wrap for integrity. Infants and children with severe generalized RDEB and poor growth require attention to fluid and electrolyte balance and may require nutritional support, including feeding gastrostomy. Anemia is treated with iron supplements and transfusions as needed. Other nutritional supplements may include calcium, vitamin D, selenium, carnitine, and zinc. Occupational therapy may help prevent hand contractures. Surgical release of fingers often needs to be repeated.

*Prevention of primary manifestations:* If a fetus is known to be affected with any form of DEB, cesarean delivery may reduce trauma to the skin during delivery; age-appropriate play involving activities that cause minimal trauma to the skin is encouraged; dressings and padding are needed to protect bony prominences from blister-inducing impact.

*Surveillance:* Beginning in the second decade of life, biopsies of abnormal-appearing wounds that do not heal or have exuberant scar tissue are indicated for evidence of squamous cell carcinoma. Suggested regular testing includes screening for anemia and deficiencies of iron, zinc, vitamin D, selenium, and carnitine every 6-12 months. Yearly echocardiograms to identify dilated cardiomyopathy and bone mineral density studies to identify osteoporosis are recommended.

*Agents/circumstances to avoid:* Poorly fitting or coarse-textured clothing and footwear; activities/bandages that traumatize the skin.

*Evaluation of relatives at risk:* Evaluating an at-risk newborn for evidence of blistering is appropriate so that trauma to the skin can be avoided as much as possible.

## Genetic counseling

Dystrophic epidermolysis bullosa is inherited in either an autosomal dominant (DDEB) or autosomal recessive (RDEB) manner. Molecular characterization of pathogenic variants is the only accurate method to determine mode of inheritance and recurrence risk; phenotype severity and IF/EM findings alone are not sufficient.

- DDEB. About 70% of individuals diagnosed with DDEB are reported to have an affected parent. If a parent of a proband with DDEB is affected, the risk to the sibs is 50%. Each child of an individual with DDEB has a 50% chance of inheriting the pathogenic variant.
- RDEB. Each sib of an affected individual whose parents are both carriers has at conception a 25% chance of being affected, a 50% chance of being an asymptomatic carrier, and a 25% chance of being unaffected and not a carrier.

Once the *COL7A1* pathogenic variant(s) have been identified in an affected family member, prenatal testing for a pregnancy at increased risk and preimplantation genetic testing are possible.

## GeneReview Scope

### Dystrophic Epidermolysis Bullosa (DEB): Included Phenotypes

- Recessive DEB severe generalized (RDEB-sev gen)
- Recessive DEB generalized and localized (RDEB-gen and -loc)
- Dominant DEB (DDEB) (all subtypes)

For synonyms and outdated names see Nomenclature.

## Diagnosis

Dystrophic epidermolysis bullosa (DEB) is a genetic disorder affecting skin and nails that usually presents at birth. Currently, the classification of DEB is based on the publication of the consensus meeting of 2013 [Fine et al 2014]. Diagnosis is based on clinical suspicion in an individual with fragile skin, a family history of DEB, and diagnostic testing. Molecular genetic analysis is the most definitive test, but direct immunofluorescence (IF) and/or transmission electron microscopy (EM) may be helpful especially in classifying subtypes.

DEB is divided into two major types depending on inheritance pattern: recessive dystrophic epidermolysis bullosa (RDEB) and dominant dystrophic epidermolysis bullosa (DDEB). Each type is further divided into multiple clinical subtypes (see Nomenclature). Absence of a known family history of DEB does not preclude the diagnosis.

## Suggestive Findings

Dystrophic epidermolysis bullosa (DEB) **should be suspected** in individuals with the following clinical findings:

- Fragility of the skin, manifest by blistering with minimal trauma that heals with milia and scarring
- Blistering and erosions that may:
  - Lead to aplasia cutis congenita at birth (absence of skin, especially on extremities)
  - Be present in the neonatal period
  - Affect the whole body including mucous membranes (most severe forms) or primarily the hands, feet, knees, and elbows (milder forms)
  - Lead to mutilating pseudosyndactyly of the hands and feet (severe forms)
  - Lead to oral and/or esophageal scarring and strictures
  - Lead to corneal erosions with resulting scarring leading to loss of vision
  - Predispose to squamous cell carcinoma
- Dystrophic or absent nails, especially toenails
- Family history consistent with either an autosomal recessive or an autosomal dominant inheritance pattern

## Establishing the Diagnosis

The diagnosis of DEB is **established** in a proband with characteristic clinical findings and either biallelic pathogenic (or likely pathogenic) variants (RDEB) or a heterozygous pathogenic (or likely pathogenic) variant (DDEB) in *COL7A1* identified on molecular genetic testing (see Table 1). If molecular genetic testing is not diagnostic, examination of a skin biopsy (see Skin Biopsy) with direct IF for specific cutaneous markers and/or EM may be necessary. Routine histology is not useful.

Note: Per ACMG variant interpretation guidelines, the terms "pathogenic variants" and "likely pathogenic variants" are synonymous in a clinical setting, meaning that both are considered diagnostic and both can be used for clinical decision making. Reference to "pathogenic variants" in this section is understood to include any likely pathogenic variants.

It should be noted that not all clinicians have access to the diagnostic tools described in this section (molecular genetic testing, specialized tests on a skin biopsy). A recent study compared a matrix of clinical findings with genetic confirmation in 74 cases and found a high concordance to type and subtype of EB. This technique may be useful in developing countries [Yenamandra et al 2017].

Molecular genetic testing approaches can include a combination of **gene-targeted testing** (single-gene testing, concurrent or serial single-gene testing, multigene panel) and **comprehensive genomic testing** (chromosomal microarray analysis, exome sequencing, exome array, genome sequencing) depending on the phenotype.

Gene-targeted testing requires that the clinician determine which gene(s) are likely involved, whereas genomic testing does not. Because the phenotype of DEB is broad, individuals with the distinctive findings described in Suggestive Findings are likely to be diagnosed using gene-targeted testing (see Option 1), whereas those with a phenotype indistinguishable from many other inherited disorders with epidermolysis bullosa (EB), or presenting at birth or in the neonatal period before more advanced disease progression has occurred, are more likely to be diagnosed using genomic testing (see Option 2).

## Option 1

When the phenotypic and laboratory findings suggest the diagnosis of DEB molecular genetic testing approaches can include **single-gene testing** or use of a **multigene panel**:

- **Single-gene testing.** Sequence analysis of *COL7A1* detects small intragenic deletions/insertions and missense, nonsense, and splice site variants; typically, exon or whole-gene deletions/duplications are not detected.

Perform sequence analysis first. If no pathogenic variant is found or if only a single pathogenic variant is identified in an individual in whom recessive DEB is suspected, perform gene-targeted deletion/duplication analysis to detect intragenic deletions or duplications.

- **An epidermolysis bullosa multigene panel** that includes *COL7A1* and other genes of interest (see Differential Diagnosis) is most likely to identify the genetic cause of the condition while limiting identification of variants of uncertain significance and pathogenic variants in genes that do not explain the underlying phenotype. Note: (1) The genes included in the panel and the diagnostic sensitivity of the testing used for each gene vary by laboratory and are likely to change over time. (2) Some multigene panels may include genes not associated with the condition discussed in this *GeneReview*. (3) In some laboratories, panel options may include a custom laboratory-designed panel and/or custom phenotype-focused exome analysis that includes genes specified by the clinician. (4) Methods used in a panel may include sequence analysis, deletion/duplication analysis, and/or other non-sequencing-based tests. For this disorder a multigene panel that also includes deletion/duplication analysis is recommended (see Table 1).

For an introduction to multigene panels click [here](#). More detailed information for clinicians ordering genetic tests can be found [here](#).

## Option 2

When the phenotype is indistinguishable from many other inherited disorders characterized by epidermolysis bullosa, **comprehensive genomic testing** (which does not require the clinician to determine which gene[s] are likely involved) is the best option. **Exome sequencing** is most commonly used; **genome sequencing** is also possible.

**Exome array** (when clinically available) may be considered if exome sequencing is not diagnostic.

For an introduction to comprehensive genomic testing click [here](#). More detailed information for clinicians ordering genomic testing can be found [here](#).

**Table 1.** Molecular Genetic Testing Used in Dystrophic Epidermolysis Bullosa

Gene <sup>1</sup>	Method	Proportion of Probands with a Pathogenic Variant <sup>2</sup> Detectable by Method
COL7A1 <sup>3</sup>	Sequence analysis <sup>4</sup>	95% <sup>5</sup>
	Gene-targeted deletion/duplication analysis <sup>6</sup>	<2% <sup>7</sup>

1. See Table A. Genes and Databases for chromosome locus and protein.

2. See Molecular Genetics for information on allelic variants detected in this gene.

3. Some pathogenic variants in *COL7A1* have been described in both recessive and dominant inheritance patterns [Almaani et al 2011]. If two variants in *COL7A1* are found, parental testing may be necessary to establish that the variants are biallelic.

4. Sequence analysis detects variants that are benign, likely benign, of uncertain significance, likely pathogenic, or pathogenic. Variants may include small intragenic deletions/insertions and missense, nonsense, and splice site variants; typically, exon or whole-gene deletions/duplications are not detected. For issues to consider in interpretation of sequence analysis results, click [here](#).

5. Pathogenic variant detection rate by sequence analysis in individuals with biopsy-diagnosed DEB is 95% [Kern et al 2006, Bale & Pfindner 2014, Pfindner et al 2017].

6. Gene-targeted deletion/duplication analysis detects intragenic deletions or duplications. Methods used may include a range of techniques such as quantitative PCR, long-range PCR, multiplex ligation-dependent probe amplification (MLPA), and a gene-targeted microarray designed to detect single-exon deletions or duplications.

7. Proportion of probands with a pathogenic variant detectable by gene-targeted deletion/duplication analysis is <1% for dominant DEB and <2% for recessive DEB [Pfindner et al 2017].

## Skin Biopsy

A definitive diagnosis of EB is made most directly by molecular genetic analysis. In the past, when only single-gene sequencing was available, it was imperative to perform a biopsy first to determine which single gene(s) to analyze. However, now that multigene panels are available [Lucky et al 2018], some clinicians prefer to avoid biopsy unless genetic analysis fails to yield a diagnosis [Pfindner 2015, Tenedini et al 2015].

If a biopsy is determined to be necessary for diagnosis, it should be taken from the leading edge of a fresh blister (<12 hours old) or of a mechanically induced blister and should include some normal adjacent skin; older blisters undergo changes that may obscure the diagnostic morphology. Elliptic or shave excisions are often used. Although a punch biopsy can introduce confusing artifact, careful use of the punch can avoid loss of the epidermis [Intong & Murrell 2010].

**Light microscopy** is inadequate and unacceptable for the accurate diagnosis of epidermolysis bullosa.

**Immunofluorescence (IF).** Examination of a skin biopsy by IF antibody/antigen mapping is an appropriate way to establish the diagnosis of DEB. Direct IF may reveal the level of clefting in the skin and help establish the broad category of EB type. Even without a split, presence or absence of specific proteins in the skin may also determine the type of EB. IF also has the advantage of a rapid turnaround time [Pohla-Gubo et al 2010, Meester et al 2018].

Characteristic findings:

- Staining of collagen VII using antibodies is diminished or absent.
- In milder forms of RDEB and in DDEB, staining for collagen VII may appear normal, but cleavage planes are below the lamina densa.
- Normal staining for other antigens (e.g., laminin 332, collagen XVII, plectin,  $\alpha6\beta4$  integrin, and keratins 5 and 14) helps to confirm the diagnosis of DEB.

**Transmission electron microscopy (TEM).** Sometimes, especially in milder forms of EB, direct IF studies are not sufficient to make the diagnosis because near-normal antigen levels may be detected and no cleavage plane is observed. In such cases, TEM examination of the skin biopsy can be helpful in examining cellular structures [Eady & Dopping-Hepenstal 2010].

Characteristic findings:

- **All DEB.** Cleavage is observed below the lamina densa of the basement membrane zone.
- **Recessive DEB (RDEB) severe generalized.** Anchoring fibrils are markedly reduced, absent, or abnormal in morphology.
- **Dominant DEB (DDEB), RDEB-gen and -loc**
  - Anchoring fibrils may appear reduced in number and/or show altered morphology.
  - Intracellular retention of collagen VII can be observed in some individuals.
  - Collagen VII may be retained intracellularly within the basal keratinocytes instead of being transported to the basement membrane zone in some individuals who have transient blistering in the newborn period.

## Clinical Characteristics

### Clinical Description

Before the molecular basis of dystrophic epidermolysis bullosa (DEB) was understood, types and subtypes were identified based primarily on clinical features, mode of inheritance, and the presence or absence of collagen VII and anchoring fibrils detected on skin biopsy. The current classification system is based on inheritance pattern (autosomal dominant DEB [DDEB] vs autosomal recessive DEB [RDEB]) and is further stratified by collagen VII staining and the specific *COL7A1* pathogenic variant that is identified in a given affected individual (see Nomenclature) [Fine et al 2014]. For the purposes of this *GeneReview* the terms "recessive DEB severe generalized" (RDEB-sev gen), "recessive DEB generalized and localized" (which includes several further subtypes), and "dominant DEB" (DDEB) (which also includes further subtypes) have been used and are discussed below.

See Figure 1.

### Recessive DEB Severe Generalized (RDEB-sev gen)

In this classic severe form of RDEB, blisters are present at birth or become apparent in the neonatal period. Medical consequences of RDEB-sev gen have been recently reviewed [Fine & Mellerio 2009a, Fine & Mellerio 2009b, Murrell 2010, Li et al 2017].

### Dermatologic and skin cancer risk

- Aplasia cutis congenita, especially of the extremities, which can occur in any type of EB, may be found in the newborn period.
- Blisters can affect the whole body including the skin, oral mucosa, esophageal mucosa, and corneas as early as the newborn period. Chronic nonhealing wounds and secondary infection are common, often with *Staphylococcus*, *Pseudomonas*, and *Streptococcus*.
- Blistering continues throughout life with scarring that may lead to disfigurement and orthopedic issues (see **Orthopedic** below).
- Many individuals develop large irregular brown patches that histologically comprise collections of nevus cells and are called EB nevi [Lanschuetzer et al 2010]. No instances of melanoma arising in these nevi have been reported to date.



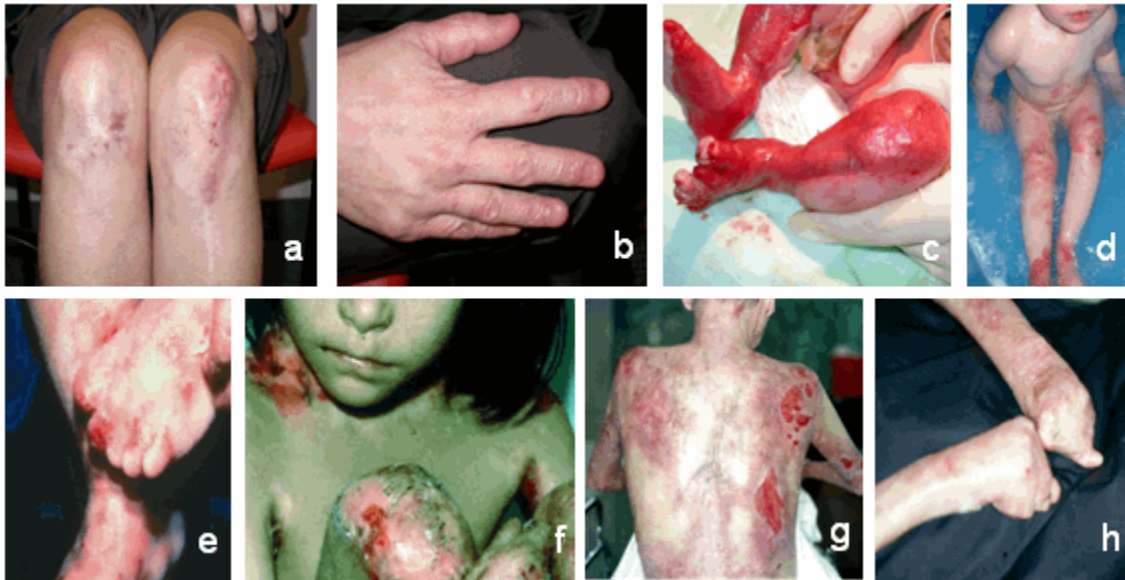

**Figure 1.** Common findings of dystrophic epidermolysis bullosa:

- a, b. Scarring on knees and hands and dystrophic nails found in dominant DEB in an adult
- c. Aplasia cutis congenita in a newborn with recessive DEB
- d. Generalized blistering in a child with recessive DEB
- e. Scarring of feet with pseudosyndactyly of toes caused by scarring in recessive DEB
- f. Severe generalized blistering in recessive DEB in an adult
- g. Severe generalized scarring in a young adult with recessive DEB
- h. Pseudosyndactyly caused by scarring in recessive DEB in an adult

- The lifetime risk of aggressive squamous cell carcinoma (SCC) is greater than 90% with significant metastatic potential [Fine et al 2009]. SCC usually appears in the third decade but can appear as early as the second decade [Ayman et al 2002]. Affected individuals usually succumb to aggressive metastatic SCC [Mellerio et al 2016].

### Oral, gastrointestinal, growth, and nutritional issues

- Oral involvement may lead to fusion of the tongue to the floor of the mouth (ankyloglossia) and progressive diminution of the size of the oral cavity and mouth opening (microstomia), which, along with poor dental hygiene and caries, impairs food intake and ultimately nutrition [Krämer et al 2012].
- Esophageal blisters and erosions as well as webs and strictures can cause severe dysphagia with resultant poor nutrition [Azizkhan et al 2006, Mortell & Azizkhan 2010]. Rarely, affected individuals can have esophageal disease with few or no skin manifestations. Gastroesophageal reflux disease is also common.
- Anal erosions, poor intake of fluid and fiber, and use of opioid analgesics contribute to frequent severe constipation.
- Malnutrition caused by poor intake and an increased nutritional demand for tissue healing can result in growth restriction in young children and absent or delayed puberty in older children.
- Vitamin and mineral deficiencies can occur especially with iron, zinc, carnitine, selenium, and vitamin D [Haynes 2010].
  - Anemia results from poor iron intake and the anemia of chronic disease with bone marrow suppression.
  - Zinc deficiency may impede proper healing of skin wounds.

- Carnitine and selenium deficiencies have been associated with cardiomyopathy in other conditions and may contribute to this finding in DEB.
- Osteopenia and osteoporosis is often associated with vitamin D deficiency, and results from poor nutrition, lack of exposure to adequate sunlight, and inactivity [Martinez & Mellerio 2010, Rodari et al 2017].

**Ocular.** Corneal erosions can lead to scarring and loss of vision [Matsumoto et al 2005].

**Cardiac.** Dilated cardiomyopathy, sometimes associated with selenium and carnitine deficiency, has been reported in RDEB and can be fatal in some cases [Lara-Corrales et al 2010, Ryan et al 2016].

**Urologic/renal.** Urethral erosions, strictures, bladder dysfunction, and glomerulonephritis can occur, sometimes leading to renal failure [Fine et al 2004].

**Orthopedic.** Individuals with RDEB tend to get contractures and pseudosyndactyly of the fingers resulting in a "mitten" or "cocoon" hand and consequent impairment of function and decreased quality of life [Eismann et al 2014]. Although fusion of the toes is not detrimental to function, painful blistering and progressive contractures of the foot and ankle as well as the larger joints (knees, hips, neck) can interfere with ambulation and function.

**Psychosocial.** Severe stress may affect the affected individual and family because of the complications of this disorder and the chronic pain endured by most individuals with EB. Quality of life can be decreased and psychosocial disorders including anxiety, depression, and drug dependence/abuse may occur in older persons [Frew & Murrell 2010] – although a recent study showed that pain in individuals with DEB is not correlated with anxiety or depression [Fortuna et al 2016].

## Recessive DEB Generalized and Localized

Multiple clinical phenotypes make up the spectrum of RDEB, many of which are not as severe as RDEB-sev gen. The phenotype may be mild, with blistering localized to hands, feet, knees, and elbows as well as dystrophic nails, or relatively more widespread including flexural areas and trunk, but without the severe, mutilating scarring seen in RDEB-sev gen. Onset of blistering ranges from birth to childhood depending on type.

Some distinctive features of the less common RDEB-gen and -loc variants:

- **RDEB inversa.** Blistering and skin atrophy occurs on the trunk, neck, thighs, and legs while few changes are observed on the hands, feet, elbows, or knees. Otherwise, the phenotype resembles DEB types with blistering and resulting scarring. Blisters of the hands and feet may be present in infancy.
- **RDEB pretibial and pruriginosa** often affect the shins. Pretibial blisters develop into prurigo-like hyperkeratotic lesions. The lesions occur predominantly on the pretibial areas, sparing the knees and other parts of the skin. Other findings include nail dystrophy, small, white scars (albopapuloid skin lesions), and hypertrophic scars without pretibial predominance.
- **RDEB generalized intermediate (RDEB-gen intermediate)** exhibits widespread blistering with scarring, milia, and nevi. Pseudosyndactyly may occur along with oral lesions and damaged or absent nails. Growth retardation is possible but not as severe as with RDEB-sev gen. Squamous cell carcinoma also develops in some affected individuals.
- **RDEB localized** exhibits blistering with scarring which may be severe but is localized to the hands and feet. Other sites are not affected. The nails are often absent. Growth restriction and systemic illness are also absent. Squamous cell carcinoma has not been reported in individuals who have this subtype.
- **RDEB centripetalis (RDEB-CE)** is apparent at birth and involves the hands, feet, and pretibial areas only. Nails are absent. Growth retardation and systemic illness have not been reported. Squamous cell carcinoma has not been reported in individuals with this subtype.
- **Bullous dermolysis of the newborn** often has only transient blistering limited to the newborn period [Fassihi et al 2005]. Molecular genetic testing of these individuals reveals heterozygous *COL7A1*



pathogenic variants or (rarely) biallelic *COL7A1* pathogenic variants [Frew et al 2011, Boccaletti et al 2015, Diociaiuti et al 2016].

## Dominant DEB (DDEB)

In this milder form of DEB, blistering is often limited to the hands, feet, knees, and elbows. Blistering may be relatively benign but nonetheless heals with scarring. Dystrophic nails, especially toenails, are common and loss of nails may occur. In the mildest forms, dystrophic nails may be the only characteristic noted [Dharma et al 2001, Sato-Matsumura et al 2002, Tosti et al 2003]. Blistering in DDEB often improves somewhat with age, possibly as a result of reduced physical activity. The subtypes of DDEB resemble those of RDEB but may present with milder manifestations. There may be great clinical variability among members of the same family.

- **DDEB generalized (DDEB-gen)** is a milder form of EB in which a single pathogenic variant in *COL7A1* results in a generalized blistering disease that affects most sites of friction in infancy but often evolves to less severe disease in adulthood. Blisters form with scarring and the nails are often absent. Other systems are generally unaffected and growth retardation and squamous cell carcinoma are rarely reported.
- **DDEB pretibial and pruriginosa** represent the same phenotypes as RDEB pretibial and pruriginosa (see above); however, heterozygous pathogenic variants in *COL7A1* lead to an autosomal dominant pattern of inheritance.
- **DDEB localized, nails only** affects the nails, which are dystrophic and fragile. No skin findings are identified. Other family members, however, may have more severe manifestations.

## Genotype-Phenotype Correlations

### Recessive DEB (RDEB)

- **The severest forms** are caused by biallelic pathogenic variants in *COL7A1* that result in either null or out-of-frame variants from insertions/deletions, single-base changes, and splice junction [Mellerio et al 1999a, Gardella et al 2002a, Gardella et al 2002b, Mallipeddi et al 2003]. The severity may be related to the position of the stop codon [Tamai et al 1999]; however, the presence or absence of some functional protein appears to be the most important factor in determining the disease severity.
- **Moderately severe forms** generally result from glycine substitution within the Gly-X-Y domain on one allele and a premature stop codon on the other allele; only a small amount of partially functional protein is made [Murata et al 2000, Dharma et al 2001, Varki et al 2007].
- **Less severe forms** generally result from other (non-glycine) amino acid substitutions and splice junction variants; there is wide phenotypic variability, and more than 700 pathogenic variants have been reported in the literature [Ashton et al 1999, Mellerio et al 1999b, Whittock et al 1999, Gardella et al 2002a, Murata et al 2004, Sawamura et al 2005, Varki et al 2007].

**Dominant DEB (DDEB).** Most DDEB results from dominant-negative amino acid substitutions of glycine in the collagenous triple helical domain of collagen VII, although a few splice junction and other amino acid substitutions have been reported. Phenotypes may show inter- and intrafamilial variability with the same pathogenic variant [Murata et al 2000, Vaccaro et al 2000, Mallipeddi et al 2003, Nakamura et al 2004, Wessagowit et al 2005].

## Penetrance

Until recently, pathogenic variants in *COL7A1* were considered to be 100% penetrant when family members were evaluated for mild features of the disease. However, in several families, an individual with DDEB and a known *COL7A1* pathogenic variant had relatives with the same variant who had no signs of the disease. Penetrance therefore appears to be less than 100%, at least in DDEB [Almaani et al 2011; Authors, unpublished observations].

## Nomenclature

Recessive DEB severe generalized (RDEB-sev gen) was originally called Hallopeau-Siemens type (RDEB-HS).

Recessive DEB generalized intermediate (RDEB-gen intermed) and RDEB localized (RDEB-loc) were originally called non-Hallopeau-Siemens type (RDEB-non-HS).

The nomenclature for DEB has changed four times in the last 15 years. The most recent classification system, referred to as the "onion skin" terminology, arose from an international consensus meeting, the recommendations of which were published in June 2014 [Fine et al 2014]. This classification system starts by dividing DEB into the inheritance pattern and follows with a histologic description of collagen VII staining, then the specific *COL7A1* pathogenic variant that has been described in the affected individual (see Table 2).

For information on the newest nomenclature recommendations that pertain to epidermolysis bullosa simplex and junctional epidermolysis bullosa, see Table 3 (pdf).

**Table 2.** Comparison of 2008 DEB Nomenclature with Proposed "Onion Skin" Terminology – Representative Examples

Old Name <sup>1</sup>	2014 Nomenclature
RDEB, severe generalized	RDEB generalized severe, collagen VII absent, <i>COL7A1</i> pathogenic variants (specify type)
RDEB, generalized other	RDEB generalized intermediate, collagen VII reduced staining, <i>COL7A1</i> pathogenic variants (specify type)
DEB-BDN	DEB-BDN, granular intraepidermal collagen VII staining, <i>COL7A1</i> AD or AR pathogenic variants (specify)
DDEB generalized	DDEB generalized, normal collagen VII staining, <i>COL7A1</i> pathogenic variant (specify)

BDN = bullous dermolysis of newborn; DDEB = dominant dystrophic epidermolysis bullosa; RDEB = recessive dystrophic epidermolysis bullosa

1. Per 2008 recommendations

## Prevalence

According to the National EB Registry, the overall prevalence of EB is 11.07 per one million live births [Fine 2016]. The prevalence of DDEB and RDEB, respectively, is 1.49 and 1.35 per one million live births.

The carrier frequency of RDEB in the US population has been estimated at one in 370 [Pfundner et al 2001].

## Genetically Related (Allelic) Disorders

No phenotypes other than those discussed in this *GeneReview* are known to be associated with pathogenic variants in *COL7A1*.

## Differential Diagnosis

The four major types of epidermolysis bullosa (EB) syndrome, caused by pathogenic variants in 20 different genes, are EB simplex (EBS), junctional EB (JEB), dystrophic EB (DEB), and Kindler syndrome (see Table 4). While agreement exists as to diagnostic criteria for some types of epidermolysis bullosa, the validity of rarer subtypes and their diagnostic criteria are disputed. See Murrell [2010] for excellent clinical reviews and Fine et al [2014] (full text; note especially Tables I and VII) for the revised classification system.

The four major types of EB share fragility of the skin, manifested by blistering and/or erosions with little or no trauma. A positive Nikolsky sign (blistering of uninvolved skin after rubbing) is common to all types of EB. No clinical findings are specific to a given type; thus, establishing the EB type requires further laboratory evaluation.

Molecular genetic testing may be used to establish a diagnosis (see Establishing the Diagnosis). Alternatively, a fresh skin biopsy from a newly induced blister that is stained by indirect immunofluorescence for critical basement membrane protein components can be performed. The diagnosis is established by determining the cleavage plane and the presence/absence and distribution of these protein components. Electron microscopy is also diagnostic and often more useful in milder forms of EB.

Clinical examination is useful in determining the extent of blistering, the presence of oral and other mucous membrane lesions, and the presence and extent of scarring.

The limitations of clinical findings in establishing the type of EB include the following:

- In young children and neonates, the extent and severity of blistering and scarring may not be established or significant enough to allow identification of EB type.
- Mucosal and nail involvement and the presence or absence of milia may not be helpful discriminators.
- Post-inflammatory changes such as those seen in EBS, Dowling-Meara type (EBS-DM) are often mistaken for scarring or mottled pigmentation.
- Scarring can occur in EB simplex and junctional EB as a result of infection of erosions or scratching, which further damages the exposed surface.
- Congenital absence of the skin can be seen in any of the three major types of EB (i.e., EBS, JEB, DEB) and is not a discriminating diagnostic feature.

Table 4. Epidermolysis Bullosa Types

Extent of Blistering	Clinical Features <sup>1</sup>			EB Type	EB Subtype	Gene	MOI	Skin Biopsy Findings (Level of Cleavage)
	Presence of Oral/Other Mucous Membrane Lesions	Presence/Extent of Scarring	Other (Associated Gene) <sup>1</sup>					
Mild to severe depending on gene &/or variant	Mucous membrane involvement in severe forms	<ul style="list-style-type: none"> <li>Not a consistent feature</li> <li>Scarring reported in <i>KLHL24</i>-related EB</li> <li>Severe keratoderma</li> </ul>	<ul style="list-style-type: none"> <li>Dilated cardiomyopathy &amp;/or woolly hair (<i>DSP</i>)</li> <li>Ectodermal dysplasia (<i>PKP1</i>)</li> <li>Right ventricular cardiomyopathy (<i>JUP</i>)</li> <li>Kindler-like phenotype w/ neuropathy (<i>CDI51</i>)</li> <li>Muscular dystrophy &amp;/or pyloric atresia (<i>PLEC</i>)</li> <li>Hereditary sensory &amp; autonomic neuropathy Type VI (<i>DST</i>)</li> <li>Alopecia &amp; cardiomyopathy (<i>KLHL24</i>)</li> </ul>	EBS <sup>3</sup>	EBS suprabasal	<i>TGM5</i> <i>DSP</i> <i>PKP1</i> <i>JUP</i> <i>KRT5</i> <i>KRT14</i> <i>CDI51</i> <i>EXPH5</i> <i>PLEC</i> <i>DST</i>	AR     AD (AR <sup>2</sup> )         AR	In all EBS: a split above dermal-epidermal junction at ultrastructural level
Moderate to severe depending on type of pathogenic variant	<ul style="list-style-type: none"> <li>Tooth enamel involvement (amelogenesis imperfecta)</li> <li>Oral/eye/throat lesions (JEB-LOC syndrome<sup>4</sup>)</li> </ul>	<ul style="list-style-type: none"> <li>Granulation tissue formed on skin around oral &amp; nasal cavities, fingers, &amp; toes, &amp; internally around upper airway &amp; nails suggests JEB-GS.</li> </ul>	<ul style="list-style-type: none"> <li>Hoarseness</li> <li>Prone to sepsis</li> <li>Alopecia (<i>COL17A1</i> especially)</li> <li>Urogenital anomalies (<i>ITGB4</i>)</li> <li>Congenital interstitial lung disease, nephrotic syndrome (<i>ITGA3</i>)</li> </ul>	JEB	JEB severe generalized  JEB generalized & localized	<i>LAMA3</i> <i>LAMB3</i> <i>LAMC2</i> <i>LAMA3</i> <i>LAMB3</i> <i>LAMC2</i> <i>COL17A1</i> <i>ITGB4</i> <i>COL17A1</i>	AR    AR         AR	In all JEB: a split at level of lamina lucida, either: <ul style="list-style-type: none"> <li>W/in lamina lucida; or</li> <li>Occasionally, just above lamina lucida at hemidesmosomes (seen w/pathogenic variants in <i>COL17A1</i>, <i>ITGB4</i>, &amp; <i>ITGA6</i>)</li> </ul>

Table 4. continued from previous page.

		Clinical Features <sup>1</sup>				EB Type	EB Subtype	Gene	MOI	Skin Biopsy Findings (Level of Cleavage)
Extent of Blistering	Presence of Oral/ Other Mucous Membrane Lesions	Presence/Extent of Scarring	Other (Associated Gene) <sup>1</sup>							
Extensive; predominantly on hands & feet	Esophageal strictures in RDEB	Pseudosyndactyly (mitten deformities) caused by scarring of hands & feet in older children & adults in RDEB	<ul style="list-style-type: none"> <li>• Corneal erosions</li> <li>• Dystrophic or nail loss</li> </ul>	DEB	RDEB severe generalized	JEB w/pyloric atresia	<i>ITGB4</i> <i>ITGA6</i>	AR	Forms below the basement membrane (in superficial dermis)	
					RDEB generalized & localized					JEB w/ respiratory & renal involvement	ITGA3
Fragile thin skin w/acral blistering	<ul style="list-style-type: none"> <li>• Mucous membrane involvement</li> <li>• Esophageal strictures in adulthood</li> </ul>	Skin atrophy w/tissue paper appearance	<ul style="list-style-type: none"> <li>• Photosensitivity</li> <li>• Progressive poikiloderma</li> <li>• Diffuse cutaneous atrophy</li> <li>• Telangiectasia</li> <li>• Depigmentation</li> </ul>	Kindler syndrome	DDEB (all subtypes)	NA	<i>FERMT1</i>	AR	Multiple cleavage planes; specifically epidermal, lamina lucida, & sublamina densa (multiple cleavage planes are unique to mechanobullous disorders)	
										JEB-LOC syndrome <sup>4</sup>	LAMA3A	AD

Partially adapted from Fine et al [2014]

AD = autosomal dominant; AR = autosomal recessive; DDEB = dominant dystrophic epidermolysis bullosa; EB = epidermolysis bullosa; EBS = epidermolysis bullosa simplex; JEB = junctional epidermolysis bullosa; JEB-GS = generalized severe junctional epidermolysis bullosa; MOI = mode of inheritance; RDEB = recessive dystrophic epidermolysis bullosa

1. No clinical findings are specific to a given EB type; however, some clinical findings are more likely to be associated with a single type of EB.

2. Rare cases of autosomal recessive EBS caused by *KRT5* and *KRT14* have been reported [Yasukawa et al 2002, Yiasemides et al 2008].

3. EBS is divided into suprabasal and basal EBS defined by the level of the cleavage.

4. Laryngoonychocutaneous (LOC) syndrome, or JEB-LOC (OMIM 245660), is described in Punjabi Indians. JEB-LOC has many phenotypic characteristics similar to non-Herlitz junctional epidermolysis bullosa (NH-JEB) [Figueira et al 2007, Pfindner et al 2007]. Skin fragility manifests as mild blistering and erosions of the hands and face that spread to other parts of the body and heal with crusted lesions. Neonates may have a hoarse cry and later laryngeal abnormalities and growths, conjunctival disease, abnormal nails, and hypoplastic dental enamel. Eventually, conjunctival disease and laryngeal disease may cause blindness and laryngeal disease may cause life-threatening airway obstruction requiring tracheotomy [Cohn & Murrell 2010].

## Management

### Evaluations Following Initial Diagnosis

To establish the extent of disease and needs in an individual diagnosed with dystrophic epidermolysis bullosa (DEB), the following evaluations are recommended if they have not already been completed.

#### Dermatologic and skin cancer risk

- Thorough evaluation of total skin surface for blisters, erosions, and infections
- Evaluation of crusted, nonhealing, or painful lesions in older individuals for squamous cell carcinoma (SCC)

#### Oral, gastrointestinal, and nutritional

- Examination of the mouth including mucosal blistering and erosions, dental caries, and crowding
- Barium swallow for esophageal strictures if there are symptoms of dysphagia
- Measurement of height, weight, and BMI to evaluate nutritional status and need for gastrostomy feeding
- Baseline laboratory examination for anemia and nutritional status (see Surveillance)
- Baseline DXA (dual-energy x-ray absorptiometry) scan for osteoporosis if diagnosis occurs in an older individual

**Ocular.** Ophthalmologic examination to evaluate for corneal abrasions and scars

**Cardiac.** Baseline echocardiogram

**Urologic/renal.** Baseline urinalysis to assess for hematuria and proteinuria

**Orthopedic.** Evaluation of hand function and mobility/dexterity status by a physical or occupational therapist

**Gynecologic.** Evaluation of pubertal status if individual is an adolescent at diagnosis

#### Psychosocial (psychology and social work)

- Evaluation by professional to assess for anxiety, depression, substance dependency and abuse
- Assistance with school-related issues
- Assistance with access to needed services, insurance, and handicapped accommodations

**Genetics.** Consultation with a clinical geneticist and/or genetic counselor

### Treatment of Manifestations

**Dermatologic.** Families must decide which of the many correct and effective methods of bandaging works for them: there is no "best" method. In general, however, blisters should be lanced and drained to prevent spread from fluid pressure [Denyer 2010, Pope et al 2012, El Hachem et al 2014].

In most cases, dressings for blisters and erosions involve three layers:

- **Primary (base) layer.** A primary nonadherent dressing that does not stick to the skin. Tolerance to different primary layers varies. Primary layers may include any of the following:
  - Nonstick products with or without silicone surfaces that are nonadhesive
  - Dressings impregnated or covered with an emollient (such as petrolatum) or a topical antiseptic (such as silver, medical-grade honey, or topical antibiotics if there is infection)
- **Secondary layer.** This layer provides stability for the primary layer and adds padding for protection. Rolls of soft gauze are commonly used.

- **Tertiary layer.** This layer usually has some elastic properties that secure the integrity of the primary and secondary dressings.

Nonhealing wounds may require coverage with biologic skin substitutes or temporary porcine or human cadaver skin grafts. New products involving gene-corrected autologous cells are currently in clinical trials (see Therapies Under Investigation).

Pain and itch are major factors affecting quality of life in individuals with DEB [Goldschneider et al 2014, Danial et al 2015]. A variety of topical, oral, and psychological therapies have been advocated.

**Skin infection** is common in DEB. All open wounds in EB eventually become colonized with bacteria. Clinical judgment must determine when there is significant infection that requires treatment. Many affected individuals become infected with resistant bacteria, most often methicillin-resistant *Staphylococcus aureus* (MRSA), *Pseudomonas aeruginosa*, and *Streptococcus*. Both antibiotics and antiseptics need to be employed.

**Squamous cell carcinoma (SCC).** A variety of approaches to treatment of SCC are summarized in a 2016 publication [Mellerio et al 2016]. There is no well-accepted standard of care.

**Oral, gastrointestinal, and nutritional.** In infants and children with RDEB with more severe involvement, poor growth may be a problem, requiring additional nutritional support including a feeding gastrostomy when necessary to assure adequate caloric intake [Stehr et al 2008, Mortell & Azizkhan 2010, Hubbard 2016].

Esophageal strictures and webs can be dilated repeatedly to improve swallowing [Castillo et al 2002, Kay & Wyllie 2002, Azizkhan et al 2006].

Fluid and electrolyte problems, which can be significant and even life-threatening in the neonatal period and in infants with widespread disease, require careful management.

Anemia is a chronic problem with RDEB and can be treated with oral iron supplements, intravenous iron infusions, and/or red blood cell transfusions.

Treatment of other nutritional deficiencies includes:

- Calcium and vitamin D supplementation and intravenous bisphosphonates for osteopenia and osteoporosis;
- Selenium and carnitine replacement when levels are low to possibly help prevent dilated cardiomyopathy;
- Zinc replacement when levels are low to enhance wound healing.

Good dental care is essential to insure the ability to eat and to allow for adequate caloric intake [Harris et al 2001]. Extractions for dental caries and crowding may be needed.

**Ocular.** Prophylactic use of eye lubricants and, in some cases, protective contact lenses, may prevent corneal abrasions.

**Cardiac.** Refer to a cardiologist if cardiomyopathy is detected on echocardiogram; medical treatment with beta blockers and/or ACE inhibitors may be able to control or reverse it.

**Urologic/renal.** Refer to a urologist for urethral erosions, strictures, or bladder dysfunction or to a nephrologist when hematuria or proteinuria is present, as glomerulonephritis and renal failure may occur [Almaani & Mellerio 2010].

### **Orthopedic**

- Occupational therapy may be helpful in preventing progressive hand contractures. Splinting of the hands can be problematic because of skin fragility.

- Surgical release of fingers by several methods has been described; it often needs to be performed repeatedly [Marín-Bertolín et al 1999, Glicenstein et al 2000]. Some centers advocate preservation of a functional thumb in preference to whole-hand releases.

**Gynecologic.** Delayed puberty is common in girls with poor nutrition.

- Estrogen replacement will initiate signs of puberty.
- Often menstrual periods are suppressed to prevent exacerbation of anemia.

**Psychosocial.** Psychosocial support including social services and psychological counseling is essential for managing affected individuals and their families.

## Prevention of Primary Manifestations

If a fetus is known to be affected with any form of DEB, cesarean delivery may reduce trauma to the skin during delivery.

Age-appropriate play involving activities that cause minimal trauma to the skin is encouraged.

Dressings and padding are needed to protect bony prominences from blister-inducing impact.

## Surveillance

**Table 5.** Recommended Surveillance for Individuals with DEB

System/Concern	Evaluation	Frequency
<b>Blood</b>	<ul style="list-style-type: none"> <li>• CBC &amp; differential</li> <li>• Iron</li> <li>• Total iron-binding capacity</li> <li>• Ferritin</li> <li>• Soluble transferrin receptor</li> </ul>	Every 6-12 mos to evaluate for anemia
<b>Kidney</b>	<ul style="list-style-type: none"> <li>• Renal panel</li> <li>• Urinalysis</li> </ul>	Every 6-12 mos to evaluate renal function & for cystitis
<b>Liver</b>	Liver function tests	Every 6-12 mos to evaluate for liver function <sup>1</sup>
<b>Skin</b>	Zinc	Every 6-12 mos for wound healing
<b>Bones</b>	25-OH vitamin D <sub>3</sub>	Every 6-12 mos due to risk of osteoporosis
	Bone density scan	Annually for osteoporosis
<b>Heart</b>	Selenium & carnitine	Every 6-12 mos due to risk for cardiomyopathy w/low levels
	Echocardiogram	Annually to monitor for cardiomyopathy
<b>Immune system</b>	<ul style="list-style-type: none"> <li>• C-reactive protein</li> <li>• Erythrocyte sedimentation rate</li> </ul>	Every 6-12 mos to evaluate for inflammation

1. Rarely, individuals with RDEB can develop fulminant and even fatal hepatic failure. Some of the medications used in severe RDEB for pain, itch, and/or infection may have adverse effects on liver function.

Because the lifetime risk of metastatic squamous cell carcinoma is greater than 90% in individuals with RDEB, surveillance at least yearly in the second decade of life for wounds that do not heal, have exuberant scar tissue, or otherwise look abnormal is essential. Frequent biopsies of suspicious lesions may be necessary followed by local excision. Affected individuals are often unwilling to undress completely in the clinic setting and home photographs during dressing changes may have to suffice.



## Agents/Circumstances to Avoid

Poorly fitting or coarse-textured clothing and footwear should be avoided as they can cause trauma.

In general, activities that traumatize the skin (e.g., hiking, mountain biking, contact sports) should be avoided; affected individuals who are committed to participation in such activities should be encouraged to devise ways of protecting the skin.

Most persons with DEB cannot tolerate the use of ordinary medical tape or Band-Aids<sup>®</sup>.

## Evaluation of Relatives at Risk

Evaluating an at-risk newborn for evidence of blistering is appropriate so that trauma to the skin can be avoided as much as possible.

Given the intrafamilial clinical variability, it is appropriate to clarify the genetic status of apparently asymptomatic older and younger at-risk relatives of an affected individual by molecular genetic testing of the *COL7A1* pathogenic variant in the family in order to identify as early as possible those who would benefit from prompt initiation of treatment and preventive measures.

See Genetic Counseling for issues related to testing of at-risk relatives for genetic counseling purposes.

## Pregnancy Management

Data on pregnancy and EB are limited, but a recent survey did not detect increased risk for pregnancy-related complications in women with EB [Intong et al 2017].

## Therapies Under Investigation

There are several promising therapies under current investigation including genetically corrected autologous epidermal grafts [Siprashvili et al 2016], various stem cell therapies including bone marrow transplant, mesenchymal stem cells, and IPS cells [Tamai & Uitto 2016], and gene-corrected fibroblasts [Jacków et al 2016].

A recent expedited clinical trial has shown the efficacy of autologous transgenic keratinocyte cultures used to regenerate an entire, fully functional epidermis on a child age seven years suffering from severe JEB [Hirsch et al 2017]. Similar studies are under way for DEB [Siprashvili et al 2016].

Using murine models of RDEB and murine wound models, it has been demonstrated that cultured dermal fibroblasts (either from unaffected human subjects or from individuals with RDEB, engineered to express the collagen 7 protein [C7]) can be injected into murine skin or transplanted RDEB skin equivalents and that the injected cells then secrete C7 into the papillary dermis. There, C7 incorporates into the dermal-epidermal junction (DEJ), forms new anchoring fibrils (AFs), and reverses the RDEB phenotype of poor epidermal-dermal adherence. It has also been shown that the cells could be administered intravenously (IV) at home to open wounds in the skin, promoting healing. This suggests that such cells, injected IV into an individual with RDEB, could localize within healing wounds and continually secrete C7 that could then incorporate into the DEJ and form new AFs that promote healing [Woodley et al 2013].

Search [ClinicalTrials.gov](https://clinicaltrials.gov) in the US and [EU Clinical Trials Register](https://clinicaltrialsregister.eu) in Europe for information on clinical studies for a wide range of diseases and conditions.

## Genetic Counseling

*Genetic counseling is the process of providing individuals and families with information on the nature, mode(s) of inheritance, and implications of genetic disorders to help them make informed medical and personal decisions. The*

following section deals with genetic risk assessment and the use of family history and genetic testing to clarify genetic status for family members; it is not meant to address all personal, cultural, or ethical issues that may arise or to substitute for consultation with a genetics professional. —ED.

## Mode of Inheritance

Dystrophic epidermolysis bullosa (DEB) is inherited in an autosomal dominant or autosomal recessive manner.

**Determining the mode of inheritance in a simplex case (i.e., a single occurrence in a family).** Molecular characterization of pathogenic variants is the only accurate method of determining mode of inheritance and recurrence risk. Seven individuals with a combination of a recessive pathogenic variant on one allele and a dominantly inherited amino acid substitution on the other allele have been reported, suggesting caution when predicting recurrence risk based on parental phenotype alone (i.e., without molecular genetic testing) [Varki et al 2007].

Phenotypic severity and EM/IF findings alone are not sufficient to determine mode of inheritance and recurrence risk, as phenotypic variability is extreme in recessive DEB [Hashimoto et al 1999, Vaccaro et al 2000, Mallipeddi et al 2003]. An individual with a mild phenotype and no family history may have either autosomal dominant or autosomal recessive DEB; numerous descriptions of the spectrum of phenotypes in RDEB document that some are very mild and mimic DDEB [Hashimoto et al 1999, Vaccaro et al 2000, Mallipeddi et al 2003, Varki et al 2007].

## Autosomal Dominant Inheritance – Risk to Family Members

### Parents of a proband

- Approximately 70% of individuals diagnosed with dominant DEB (DDEB) are reported to have an affected parent.
- About 30% of probands may have the disorder as the result of a *de novo* COL7A1 pathogenic variant [Varki et al 2007]; however, these numbers may not reflect the true proportion of *de novo* pathogenic variants because of bias of ascertainment.
- Molecular genetic testing is recommended for the parents of a proband with an apparent *de novo* pathogenic variant.
- If the pathogenic variant found in the proband cannot be detected in the leukocyte DNA of either parent, possible explanations include a *de novo* pathogenic variant in the proband or germline mosaicism in a parent. Maternal germline mosaicism has been reported [Cserhalmi-Friedman et al 2001, Fassih et al 2006].
- Although 70% of individuals diagnosed with DDEB have an affected parent, the family history may appear to be negative because of failure to recognize the disorder in family members or reduced penetrance. Therefore, an apparently negative family history cannot be confirmed unless appropriate molecular genetic testing has been performed on the parents of the proband.
- Note: If the parent is the individual in whom a pathogenic variant first occurred, the parent may have somatic mosaicism for the variant and may be mildly/minimally affected.

**Sibs of a proband.** The risk to the sibs of the proband depends on the genetic status of the proband's parents:

- If a parent of the proband is affected and/or is known to be heterozygous for the COL7A1 pathogenic variant, the risk to sibs of inheriting the variant is 50%. Intrafamilial clinical variability and reduced penetrance have been observed.
- If the pathogenic variant found in the proband cannot be detected in the leukocyte DNA of either parent, the risk to sibs is low (~1 in 10<sup>6</sup>) but greater than that of the general population because germline

mosaicism has been reported [Cserhalmi-Friedman et al 1999, Cserhalmi-Friedman et al 2001, Fassihi et al 2006].

- If the parents have not undergone molecular genetic testing but appear to be clinically unaffected, sibs of a proband are still presumed to be at increased risk for DDEB because of the possibility of reduced penetrance in a parent or parental germline mosaicism.

**Offspring of a proband.** Each child of an individual with DDEB has a 50% chance of inheriting the *COL7A1* pathogenic variant.

**Other family members.** The risk to other family members depends on the status of the proband's parents: if a parent has the *COL7A1* pathogenic variant, the parent's family members may be at risk.

## Autosomal Recessive Inheritance – Risk to Family Members

### Parents of a proband

- The parents of a child with recessive dystrophic epidermolysis bullosa (RDEB) are obligate heterozygotes (i.e., carriers of one *COL7A1* pathogenic variant).
- Heterozygous parents of a proband with RDEB are typically asymptomatic.
  - Heterozygosity for a *COL7A1* null variant does not result in DEB; parents heterozygous for this category of *COL7A1* pathogenic variant are asymptomatic and are not at risk for developing DEB (see Molecular Pathogenesis).
  - Heterozygosity for a *COL7A1* glycine substitution variants in the Gly-X-Y domain may or may not result in DEB; some parents heterozygous for this type of *COL7A1* pathogenic variant are affected and some are asymptomatic. This variation can occur even within members of the same family [Almaani et al 2011].

### Sibs of a proband

- At conception, each sib of an individual with RDEB whose parents are both carriers has a 25% chance of being affected, a 50% chance of being an asymptomatic carrier, and a 25% chance of being unaffected and not a carrier.
- Heterozygotes (carriers) are typically asymptomatic (see **Parents of a proband**).

**Offspring of a proband.** The offspring of an individual with RDEB are obligate heterozygotes (carriers) for a pathogenic variant in *COL7A1*.

**Other family members.** Each sib of the proband's parents is at a 50% risk of being a carrier of a *COL7A1* pathogenic variant.

### Carrier (Heterozygote) Detection

Carrier testing for at-risk relatives requires prior identification of the *COL7A1* pathogenic variants in the family.

## Related Genetic Counseling Issues

See Management, Evaluation of Relatives at Risk for information on evaluating at-risk relatives for the purpose of early diagnosis and treatment.

**Considerations in families with an apparent *de novo* pathogenic variant.** When neither parent of a proband with an autosomal dominant condition has the pathogenic variant identified in the proband or clinical evidence of the disorder, the pathogenic variant is likely *de novo*. However, non-medical explanations including alternate paternity or maternity (e.g., with assisted reproduction) and undisclosed adoption could also be explored.

### Family planning

- The optimal time for determination of genetic risk and discussion of the availability of prenatal/preimplantation genetic testing is before pregnancy.
- It is appropriate to offer genetic counseling (including discussion of potential risks to offspring and reproductive options) to young adults who are affected or at risk.

**DNA banking.** Because it is likely that testing methodology and our understanding of genes, pathogenic mechanisms, and diseases will improve in the future, consideration should be given to banking DNA from probands in whom a molecular diagnosis has not been confirmed (i.e., the causative pathogenic mechanism is unknown).

## Prenatal Testing and Preimplantation Genetic Testing

Once the *COL7A1* pathogenic variant(s) have been identified in an affected family member, prenatal testing for a pregnancy at increased risk and preimplantation genetic testing are possible.

## Resources

*GeneReviews staff has selected the following disease-specific and/or umbrella support organizations and/or registries for the benefit of individuals with this disorder and their families. GeneReviews is not responsible for the information provided by other organizations. For information on selection criteria, click [here](#).*

- **DEBRA**  
United Kingdom  
**Phone:** 01344 771961  
**Email:** [debra@debra.org.uk](mailto:debra@debra.org.uk)  
[debra.org.uk](http://debra.org.uk)
- **DEBRA International**  
[debra-international.org](http://debra-international.org)
- **debra of America**  
**Phone:** 833-debraUS  
**Email:** [staff@debra.org](mailto:staff@debra.org)  
[debra.org](http://debra.org)
- **Epidermolysis Bullosa Medical Research Foundation**  
**Phone:** 310-205-5119  
**Email:** [a.pett@bep-la.com](mailto:a.pett@bep-la.com)  
[EBMRF](http://EBMRF)
- **DEB Register**  
International registry of dystrophic epidermolysis bullosa (DEB) patients and associated *COL7A1* mutations.  
[deb-central.org](http://deb-central.org)
- **EBCare Registry**  
**Email:** [connect@invitae.com](mailto:connect@invitae.com)  
[ebcare.patientcrossroads.org](http://ebcare.patientcrossroads.org)

## Molecular Genetics

Information in the Molecular Genetics and OMIM tables may differ from that elsewhere in the GeneReview: tables may contain more recent information. —ED.

**Table A.** Dystrophic Epidermolysis Bullosa: Genes and Databases

Gene	Chromosome Locus	Protein	Locus-Specific Databases	HGMD	ClinVar
<i>COL7A1</i>	3p21.31	Collagen alpha-1(VII) chain	COL7A1 database	COL7A1	COL7A1

Data are compiled from the following standard references: gene from [HGNC](#); chromosome locus from [OMIM](#); protein from [UniProt](#). For a description of databases (Locus Specific, HGMD, ClinVar) to which links are provided, click [here](#).

**Table B.** OMIM Entries for Dystrophic Epidermolysis Bullosa ([View All in OMIM](#))

120120	COLLAGEN, TYPE VII, ALPHA-1; COL7A1
131705	TRANSIENT BULLOUS DERMOLYSIS OF THE NEWBORN; TBDN
131750	EPIDERMOLYSIS BULLOSA DYSTROPHICA, AUTOSOMAL DOMINANT; DDEB
131850	EPIDERMOLYSIS BULLOSA DYSTROPHICA, PRETIBIAL
132000	EPIDERMOLYSIS BULLOSA WITH CONGENITAL LOCALIZED ABSENCE OF SKIN AND DEFORMITY OF NAILS
226600	EPIDERMOLYSIS BULLOSA DYSTROPHICA, AUTOSOMAL RECESSIVE; RDEB
226650	EPIDERMOLYSIS BULLOSA, JUNCTIONAL 1A, INTERMEDIATE; JEB1A
604129	EPIDERMOLYSIS BULLOSA PRURIGINOSA

## Molecular Pathogenesis

*COL7A1* is expressed in the keratinocytes including the basal keratinocytes of the epidermis where the protein products are assembled into homotrimeric molecules with a helical triple collagen domain. The homotrimers then associate via disulfide bonds into homodimeric structures in the extracellular matrix below the lamina densa and form the anchoring fibrils that anchor the basement membrane to the underlying dermis. The anchoring fibrils are linked to the basement membrane through attachment to laminin 5 and the keratinocyte hemidesmosomes directly above. The intracellular keratin intermediate filament network is linked directly to the hemidesmosomes that anchor the keratinocytes to the basal lamina and to the desmosomes that lead to strong attachment of the keratinocytes to one another. These associations along with the network itself supply stability and resistance to stress that enable the keratinocytes to maintain their structural integrity during minor trauma and remain anchored to the basement membrane and dermis [Bruckner-Tuderman 1999].

Pathogenic variants in *COL7A1* can lead to reduced resistance to minor trauma and the resulting blistering that is the hallmark of DEB. The type of pathogenic variant, the biochemical properties of the substituted amino acid, and its location in the protein determine the severity of the blistering phenotype (see Genotype-Phenotype Correlations) and inheritance pattern. Intrafamilial phenotypic variability in dominant DEB suggests that other factors can affect the resistance of the cells to friction [Anton-Lamprecht & Gedde-Dahl 2002, Ortiz-Urda et al 2005].

**Gene structure.** The normal cDNA comprises 9.2 kb with an open reading frame of 8,833 nucleotides encoding 2,944 amino acids in 118 exons spanning 32 kb. For a detailed summary of gene and protein information, see Table A, **Gene**.

**Pathogenic variants.** Glycine substitution variants in the triple helical domain (Gly-X-Y; especially in exons 73, 74, and 75) predominate (>75%) in DDEB. p.Gly2034Arg and p.Gly2043Arg are the most common DDEB-causing pathogenic variants, making up 50% of the dominant pathogenic variants reported in the largest US cohort [Varki et al 2007]. Glycine substitutions as well as other amino acid substitutions and splice junction variants outside of this region may also be found in dominant DEB; often, however, inheritance pattern cannot be predicted without determination of parental phenotype and corresponding genotype.

More than 700 *COL7A1* recessive DEB-causing variants spanning the entire gene have been described for all forms of DEB [Ashton et al 1999, Mellerio et al 1999b, Whittock et al 1999, Gardella et al 2002a, Murata et al 2004, Sawamura et al 2005, Varki et al 2007]. Common pathogenic variants have been described in certain ethnic backgrounds – including c.497dupA [Ashton et al 1999, Gardella et al 2002a], c.2470dupG [Mellerio et al 1999b], p.Arg578Ter [Whittock et al 1999], c.3840delC [Whittock et al 1999], and c.4919delG [Whittock et al 1999] – and are recurrent in the US population. Each, however, accounts for no more than 1%-2% of the total number of pathogenic variants described. Null variants predominate in RDEB, though glycine substitutions and other amino acid substitutions have been described. Milder forms of RDEB are often caused by splice junction variants or other missense variants.

**Table 6.** *COL7A1* Variants Discussed in This GeneReview

DNA Nucleotide Change (Alias <sup>1</sup> )	Predicted Protein Change	Reference Sequences
c.497dupA (c.497insA)	p.Val168GlyfsTer12	NM_000094.3 NP_000085.1
c.1732C>T	p.Arg578Ter	
c.2470dupG (c.2470insG)	p.Asn825LysfsTer41	
c.3840delC	p.Gly1281ValfsTer44	
c.4919delG	p.Gly1640ValfsTer70	
c.6100G>A	p.Gly2034Arg	
c.6127G>A	p.Gly2043Arg	

Variants listed in the table have been provided by the authors. *GeneReviews* staff have not independently verified the classification of variants.

*GeneReviews* follows the standard naming conventions of the Human Genome Variation Society ([varnomen.hgvs.org](http://varnomen.hgvs.org)). See [Quick Reference](#) for an explanation of nomenclature.

1. Variant designation that does not conform to current naming conventions

**Normal gene product.** Collagen VII is a monomer of 2,944 amino acids that associates into a homotrimer with a triple helical collagenous domain. The homotrimers then associate via disulfide bonds into homodimeric structures that form the anchoring fibrils.

**Abnormal gene product.** Recessive DEB usually results from the absence of the *COL7A1* gene product as a result of premature termination codon variants on both alleles, or splicing variants leading to large deletions or out-of-frame gene products – although some glycine substitution variants have been demonstrated to have autosomal recessive as well as autosomal dominant inheritance and may lead presumably to an absent gene product (recessive) or defective gene product (dominant).

In dominant DEB, collagen VII with a glycine substitution in the collagenous domain (Gly-X-Y) may result in abnormal triple helical coiling and a partially nonfunctional protein product. These proteins may exhibit altered morphology on electron microscopy while immunofluorescent staining may be normal or slightly reduced in intensity, making diagnosis by immunofluorescent staining of a skin biopsy difficult unless a cleavage plane is

present. In addition, in-frame exon skipping may serve to modulate disease severity in recessive disease and generate a partially functional gene product [McGrath et al 1999, Varki et al 2007].

Individuals with recessive DEB severe generalized (RDEB-sev gen) have a greater-than-90% lifetime risk of aggressive metastasizing squamous cell carcinoma. The reason for the elevated risk was not clear until the study of Ortiz-Urda et al [2005], which examined Ras-driven tumorigenesis in RDEB keratinocytes and found that cells lacking collagen VII did not form tumors in mice, whereas those retaining a specific collagen VII fragment (the amino-terminal noncollagenous domain NC1) were tumorigenic. Restoring NC1 expression restored tumorigenicity in collagen VII-deficient cells. They concluded that tumor-stroma interactions mediated by collagen VII promote neoplasia, and retention of NC1 sequences in a subset of individuals with RDEB may be a factor in their increased susceptibility to squamous cell carcinoma.

## References

### Literature Cited

- Almaani N, Liu L, Dopping-Hepenstal PJ, Lai-Cheong JE, Wong A, Nanda A, Moss C, Martínéz AE, Mellerio JE, McGrath JA. Identical glycine substitution mutations in type VII collagen may underlie both dominant and recessive forms of dystrophic epidermolysis bullosa. *Acta Derm Venereol.* 2011;91:262–6. PubMed PMID: 21448560.
- Almaani N, Mellerio JE. Genitourinary tract involvement in epidermolysis bullosa. *Dermatol Clin.* 2010;28:343–6. PubMed PMID: 20447500.
- Anton-Lamprecht I, Gedde-Dahl T. Epidermolysis bullosa. In: Rimoin DL, Connor MJ, Pyeritz RE, Korf BR, Emery AEH, eds. *Principles and Practice of Medical Genetics*. 4 ed. New York, NY: Churchill Livingstone Publishers; 2002
- Ashton GH, Mellerio JE, Dunnill MG, Milana G, Mayou BJ, Carrera J, McGrath JA, Eady RA. Recurrent molecular abnormalities in type VII collagen in Southern Italian patients with recessive dystrophic epidermolysis bullosa. *Clin Exp Dermatol.* 1999;24:232–5. PubMed PMID: 10354186.
- Ayman T, Yerebakan O, Ciftcioglu MA, Alpsoy E. A 13-year-old girl with recessive dystrophic epidermolysis bullosa presenting with squamous cell carcinoma. *Pediatr Dermatol.* 2002;19:436–8. PubMed PMID: 12383103.
- Azizkhan RG, Stehr W, Cohen AP, Wittkugel E, Farrell MK, Lucky AW, Hammelman BD, Johnson ND, Racadio JM. Esophageal strictures in children with recessive dystrophic epidermolysis bullosa: an 11-year experience with fluoroscopically guided balloon dilatation. *J Pediatr Surg.* 2006;41:55–60. PubMed PMID: 16410108.
- Bale S, Pfindner EG. Exome "slice" sequencing: an alternative to sequential gene sequencing in epidermolysis bullosa (EB). Abstract 485. Nashville, TN: American College of Medical Genetics Annual Clinical Genetics Meeting. 2014.
- Boccaletti V, Zambruno G, Castiglia D, Magnani C, Tognetti E, Fabrizi G, Cortelazzi C, Pagliarello C, Di Nuzzo S. Recessive bullous dermolysis of the newborn in preterm siblings with a missense mutation in type VII collagen. *Pediatr Dermatol.* 2015;32:e42–7. PubMed PMID: 25639640.
- Bruckner-Tuderman L. Hereditary skin diseases of anchoring fibrils. *J Dermatol Sci.* 1999;20:122–33. PubMed PMID: 10379704.
- Castillo RO, Davies YK, Lin YC, Garcia M, Young H. Management of esophageal strictures in children with recessive dystrophic epidermolysis bullosa. *J Pediatr Gastroenterol Nutr.* 2002;34:535–41. PubMed PMID: 12050581.
- Cohn HI, Murrell DF. Laryngo-onycho-cutaneous syndrome. *Dermatol Clin.* 2010;28:89–92. PubMed PMID: 19945620.

- Cserhalmi-Friedman PB, Garzon MC, Guzman E, Martinez-Mir A, Chung WK, Anyane-Yeboah K, Christiano AM. Maternal germline mosaicism in dominant dystrophic epidermolysis bullosa. *J Invest Dermatol.* 2001;117:1327–8. PubMed PMID: 11710955.
- Cserhalmi-Friedman PB, Grossman J, Karpati S, Ahmad W, Horvath A, Christiano AM. Identification of a de novo glycine substitution in the type VII collagen gene in a proband with mild dystrophic epidermolysis bullosa. *Exp Dermatol.* 1999;8:143–5. PubMed PMID: 10232407.
- Daniel C, Adeduntan R, Gorell ES, Lucky AW, Paller AS, Bruckner A, Pope E, Morel KD, Levy ML, Li S, Gilmore ES, Lane AT. Prevalence and characterization of pruritus in epidermolysis bullosa. *Pediatr Dermatol.* 2015;32:53–9. PubMed PMID: 25236506.
- Denyer JE. Wound management for children with epidermolysis bullosa. *Dermatol Clin.* 2010;28:257–64. viii-ix. PubMed PMID: 20447488.
- Dharma B, Moss C, McGrath JA, Mellerio JE, Ilchysyn A. Dominant dystrophic epidermolysis bullosa presenting as familial nail dystrophy. *Clin Exp Dermatol.* 2001;26:93–6. PubMed PMID: 11260188.
- Diociaiuti A, Castiglia D, Giancristoforo S, Guerra L, Proto V, Dotta A, Boldrini R, Zambruno G, El Hachem M. Frequent occurrence of aplasia cutis congenita in bullous dermolysis of the newborn. *Acta Derm Venereol.* 2016;96:784–7. PubMed PMID: 26864810.
- Eady RA, Dopping-Hepenstal PJ. Transmission electron microscopy for the diagnosis of epidermolysis bullosa. *Dermatol Clin.* 2010;28:211–22. PubMed PMID: 20447483.
- Eismann EA, Lucky AW, Cornwall R. Hand function and quality of life in children with epidermolysis bullosa. *Pediatr Dermatol.* 2014;31:176–82. PubMed PMID: 24274904.
- El Hachem M, Zambruno G, Bourdon-Lanoy E, Ciasulli A, Buisson C, Hadj-Rabia S, Diociaiuti A, Gouveia CF, Hernández-Martín A, de Lucas Laguna R, Dolenc-Voljč M, Tadini G, Salvatori G, De Ranieri C, Leclerc-Mercier S, Bodemer C. Multicentre consensus recommendations for skin care in inherited epidermolysis bullosa. *Orphanet J Rare Dis.* 2014;9:76. PubMed PMID: 24884811.
- Fassihi H, Diba VC, Wessagowit V, Dopping-Hepenstal PJ, Jones CA, Burrows NP, McGrath JA. Transient bullous dermolysis of the newborn in three generations. *Br J Dermatol.* 2005;153:1058–63. PubMed PMID: 16225626.
- Fassihi H, Lu L, Wessagowit V, Ozoemena LC, Jones CA, Dopping-Hepenstal PJ, Foster L, Atherton DJ, Mellerio JE, McGrath JA. Complete maternal isodisomy of chromosome 3 in a child with recessive dystrophic epidermolysis bullosa but no other phenotypic abnormalities. *J Invest Dermatol.* 2006;126:2039–43. PubMed PMID: 16710310.
- Figueira EC, Crotty A, Challinor CJ, Coroneo MT, Murrell DF. Granulation tissue in the eyelid margin and conjunctiva in junctional epidermolysis bullosa with features of laryngo-onycho-cutaneous syndrome. *Clin Exp Ophthalmol.* 2007;35:163–6. PubMed PMID: 17362460.
- Fine JD. Epidemiology of inherited epidermolysis bullosa based on incidence and prevalence estimates from the national epidermolysis bullosa registry. *JAMA Dermatol.* 2016;152:1231–8. PubMed PMID: 27463098.
- Fine JD, Bruckner-Tuderman L, Eady RA, Bauer EA, Bauer JW, Has C, Heagerty A, Hintner H, Hovnanian A, Jonkman MF, Leigh I, Marinkovich MP, Martinez AE, McGrath JA, Mellerio JE, Moss C, Murrell DF, Shimizu H, Uitto J, Woodley D, Zambruno G. Inherited epidermolysis bullosa: updated recommendations on diagnosis and classification. *J Am Acad Dermatol.* 2014;70:1103–26. PubMed PMID: 24690439.
- Fine JD, Johnson LB, Weiner M, Li KP, Suchindran C. Epidermolysis bullosa and the risk of life-threatening cancers: the National EB Registry experience, 1986-2006. *J Am Acad Dermatol.* 2009;60:203–11. PubMed PMID: 19026465.



- Fine JD, Johnson LB, Weiner M, Stein A, Cash S, DeLeoz J, Devries DT, Suchindran C; National Epidermolysis Bullosa Registry. Inherited epidermolysis bullosa and the risk of death from renal disease: experience of the National Epidermolysis Bullosa Registry. *Am J Kidney Dis.* 2004;44:651–60. PubMed PMID: 15384016.
- Fine JD, Mellerio JE. Extracutaneous manifestations and complications of inherited epidermolysis bullosa: part I. Epithelial associated tissues. *J Am Acad Dermatol.* 2009a;61:367–84. PubMed PMID: 19700010.
- Fine JD, Mellerio JE. Extracutaneous manifestations and complications of inherited epidermolysis bullosa: part II. Other organs. *J Am Acad Dermatol.* 2009b;61:387–402. PubMed PMID: 19700011.
- Fortuna G, Aria M, Cepeda-Valdes R, Garcia-Garcia SC, Moreno Trevino MG, Salas-Alanís JC. Role of dystrophic epidermolysis bullosa in anxiety, depression and self-esteem: a controlled cross-sectional study. *J Dermatol.* 2016;43:70–8. PubMed PMID: 26183725.
- Frew J, Lim SW, Klausseger A, Chow CW, Tran K, Su J, Orchard D, Varigos G, Sawamura D, Nishie W, Shimizu H, Murrell DF. Autosomal dominant bullous dermolysis of the newborn associated with a heterozygous missense mutation p.G1673R in type VII collagen. *Australas J Dermatol.* 2011;52:e1–4. PubMed PMID: 22070715.
- Frew JW, Murrell DF. Quality of life measurements in epidermolysis bullosa: tools for clinical research and patient care. *Dermatol Clin.* 2010;28:185–90. PubMed PMID: 19945634.
- Gardella R, Castiglia D, Posteraro P, Bernardini S, Zoppi N, Paradisi M, Tadini G, Barlati S, McGrath JA, Zambruno G, Colombi M. Genotype-phenotype correlation in italian patients with dystrophic epidermolysis bullosa. *J Invest Dermatol.* 2002a;119:1456–62. PubMed PMID: 12485454.
- Gardella R, Zoppi N, Zambruno G, Barlati S, Colombi M. Different phenotypes in recessive dystrophic epidermolysis bullosa patients sharing the same mutation in compound heterozygosity with two novel mutations in the type VII collagen gene. *Br J Dermatol.* 2002b;147:450–7. PubMed PMID: 12207583.
- Glicenstein J, Mariani D, Haddad R. The hand in recessive dystrophic epidermolysis bullosa. *Hand Clin.* 2000;16:637–45. PubMed PMID: 11117053.
- Goldschneider KR, Good J, Harrop E, Lioffi C, Lynch-Jordan A, Martinez AE, Maxwell LG, Stanko-Lopp D; Dystrophic Epidermolysis Bullosa Research Association International. (DEBRA International). Pain care for patients with epidermolysis bullosa: best care practice guidelines. *BMC Med.* 2014;12:178. PubMed PMID: 25603875.
- Harris JC, Bryan RA, Lucas VS, Roberts GJ. Dental disease and caries related microflora in children with dystrophic epidermolysis bullosa. *Pediatr Dent.* 2001;23:438–43. PubMed PMID: 11699172.
- Hashimoto I, Kon A, Tamai K, Uitto J. Diagnostic dilemma of "sporadic" cases of dystrophic epidermolysis bullosa: a new dominant or mitis recessive mutation? *Exp Dermatol.* 1999;8:140–2. PubMed PMID: 10232406.
- Haynes L. Nutrition for children with epidermolysis bullosa. *Dermatol Clin.* 2010;28:289–301. PubMed PMID: 20447494.
- Hirsch T, Rothoef T, Teig N, Bauer JW, Pellegrini G, De Rosa L, Scaglione D, Reichelt J, Klaussegger A, Kneisz D, Romano O, Secone Seconetti A, Contin R, Enzo E, Jurman I, Carulli S, Jacobsen F, Luecke T, Lehnhardt M, Fischer M, Kueckelhaus M, Quaglino D, Morgante M, Bicciato S, Bondanza S, De Luca M. Regeneration of the entire human epidermis using transgenic stem cells. *Nature.* 2017;551:327–32. PubMed PMID: 29144448.
- Hubbard LD. Long-term outcomes in adults with recessive dystrophic epidermolysis bullosa fed by a gastrostomy tube in situ. *Int J Dermatol.* 2016;55:181–6. PubMed PMID: 26340599.
- Intong LR, Murrell DF. How to take skin biopsies for epidermolysis bullosa. *Dermatol Clin.* 2010;28:197–200. PubMed PMID: 20447481.

- Intong LRA, Choi SD, Shipman A, Kho YC, Hwang SJE, Rhodes LM, Walton JR, Chapman MG, Murrell DF. Retrospective evidence on outcomes and experiences of pregnancy and childbirth in epidermolysis bullosa in Australia and New Zealand. *Int J Womens Dermatol*. 2017;3:S1–S5. PubMed PMID: 28492031.
- Jacków J, Titeux M, Portier S, Charbonnier S, Ganier C, Gaucher S, Hovnanian A. Gene-corrected fibroblast therapy for recessive dystrophic epidermolysis bullosa using a self-inactivating COL7A1 retroviral vector. *J Invest Dermatol*. 2016;136:1346–54. PubMed PMID: 26994967.
- Kay M, Wyllie R. Endoscopic dilatation of esophageal strictures in recessive dystrophic epidermolysis bullosa: new equipment, new techniques. *J Pediatr Gastroenterol Nutr*. 2002;34:515–8. PubMed PMID: 12050577.
- Kern JS, Kohlhase J, Bruckner-Tuderman L, Has C. Expanding the COL7A1 mutation database: novel and recurrent mutations and unusual genotype-phenotype constellations in 41 patients with dystrophic epidermolysis bullosa. *J Invest Dermatol*. 2006;126:1006–12. PubMed PMID: 16484981.
- Krämer SM, Serrano MC, Zillmann G, Gálvez P, Araya I, Yanine N, Carrasco-Labra A, Oliva P, Brignardello-Petersen R, Villanueva J. DEBRA International. Oral health care for patients with epidermolysis bullosa--best clinical practice guidelines. *Int J Paediatr Dent*. 2012;22 Suppl 1:1–35. PubMed PMID: 22937908.
- Lanschuetzer CM, Laimer M, Nischler E, Hintner H. Epidermolysis bullosa nevi. *Dermatol Clin*. 2010;28:179–83. PubMed PMID: 19945633.
- Lara-Corrales I, Mellerio JE, Martinez AE, Green A, Lucky AW, Azizkhan RG, Murrell DF, Agero AL, Kantor PF, Pope E. Dilated cardiomyopathy in epidermolysis bullosa: a retrospective, multicenter study. *Pediatr Dermatol*. 2010;27:238–43. PubMed PMID: 20609141.
- Li AW, Prindaville B, Gibson TE, Wiss K. Inpatient management of children with recessive dystrophic epidermolysis bullosa: a review. *Pediatr Dermatol*. 2017;34:647–55. PubMed PMID: 28944966.
- Lucky AW, Dagaonkar N, Lammers K, Husami A, Kissell D, Zhang K. A comprehensive next-generation sequencing assay for the diagnosis of epidermolysis bullosa. *Pediatric Dermatology*. 2018;35:188–97. PubMed PMID: 29334134.
- Mallipeddi R, Bleck O, Mellerio JE, Ashton GH, Eady RA, McGrath JA. Dilemmas in distinguishing between dominant and recessive forms of dystrophic epidermolysis bullosa. *Br J Dermatol*. 2003;149:810–8. PubMed PMID: 14616374.
- Marín-Bertolín S, Amaya Valero JV, Neira Gimenez C, Marquina Vila P, Amorrortu-Velayos J. Surgical management of hand contractures and pseudosyndactyly in dystrophic epidermolysis bullosa. *Ann Plast Surg*. 1999;43:555–9. PubMed PMID: 10560876.
- Martinez AE, Mellerio JE. Osteopenia and osteoporosis in epidermolysis bullosa. *Dermatol Clin*. 2010;28:353–5. PubMed PMID: 20447502.
- Matsumoto Y, Dogru M, Tsubota K. Ocular surface findings in Hallopeau-Siemens subtype of dystrophic epidermolysis bullosa: report of a case and literature review. *Cornea*. 2005;24:474–9. PubMed PMID: 15829808.
- McGrath JA, Ashton GH, Mellerio JE, Salas-Alanis JC, Swensson O, McMillan JR, Eady RA. Moderation of phenotypic severity in dystrophic and junctional forms of epidermolysis bullosa through in-frame skipping of exons containing non-sense or frameshift mutations. *J Invest Dermatol*. 1999;113:314–21. PubMed PMID: 10469327.
- Meester I, Igoucheva O, Alexeev V, South A, Moreno-Treviño MG, Salas-Alanis JC. High concordance between clinical diagnosis of epidermolysis bullosa and immunofluorescence with a small, well-matched antibody panel. *Australas J Dermatol*. 2018;59:73–6. PubMed PMID: 28707324.
- Mellerio JE, Ashton GH, Mohammedi R, Lyon CC, Kirby B, Harman KE, Salas-Alanis JC, Atherton DJ, Harrison PV, Griffiths WA, Black MM, Eady RA, McGrath JA. Allelic heterogeneity of dominant and

- recessive COL7A1 mutations underlying epidermolysis bullosa pruriginosa. *J Invest Dermatol.* 1999a;112:984–7. PubMed PMID: 10383749.
- Mellerio JE, Robertson SJ, Bernardis C, Diem A, Fine JD, George R, Goldberg D, Halmos GB, Harries M, Jonkman MF, Lucky A, Martinez AE, Maubec E, Morris S, Murrell DF, Palisson F, Pillay EI, Robson A, Salas-Alanis JC, McGrath JA. Management of cutaneous squamous cell carcinoma in patients with epidermolysis bullosa: best clinical practice guidelines. *Br J Dermatol.* 2016;174:56–67. PubMed PMID: 26302137.
- Mellerio JE, Salas-Alanis JC, Amaya-Guerra M, Tamez E, Ashton GH, Mohammedi R, Eady RA, McGrath JA. A recurrent frameshift mutation in exon 19 of the type VII collagen gene (COL7A1) in Mexican patients with recessive dystrophic epidermolysis bullosa. *Exp Dermatol.* 1999b;8:22–9. PubMed PMID: 10206718.
- Mortell AE, Azizkhan RG. Epidermolysis bullosas: management of esophageal strictures and enteric access by gastrostomy. *Dermatol Clin.* 2010;28:311–8. PubMed PMID: 20447496.
- Murata T, Masunaga T, Ishiko A, Shimizu H, Nishikawa T. Differences in recurrent COL7A1 mutations in dystrophic epidermolysis bullosa: ethnic-specific and worldwide recurrent mutations. *Arch Dermatol Res.* 2004;295:442–7. PubMed PMID: 14727126.
- Murata T, Masunaga T, Shimizu H, Takizawa Y, Ishiko A, Hatta N, Nishikawa T. Glycine substitution mutations by different amino acids in the same codon of COL7A1 lead to heterogeneous clinical phenotypes of dominant dystrophic epidermolysis bullosa. *Arch Dermatol Res.* 2000;292:477–81. PubMed PMID: 11142768.
- Murrell D. *Epidermolysis Bullosa: Part I – Pathogenesis and Clinical Features.* 1 ed. Vol 28-1. Dermatologic Clinics, Elsevier; 2010.
- Nakamura H, Sawamura D, Goto M, Sato-Matsumura KC, LaDuca J, Lee JY, Masunaga T, Shimizu H. The G2028R glycine substitution mutation in COL7A1 leads to marked inter-familial clinical heterogeneity in dominant dystrophic epidermolysis bullosa. *J Dermatol Sci.* 2004;34:195–200. PubMed PMID: 15113589.
- Ortiz-Urda S, Garcia J, Green CL, Chen L, Lin Q, Veitch DP, Sakai LY, Lee H, Marinkovich MP, Khavari PA. Type VII collagen is required for Ras-driven human epidermal tumorigenesis. *Science.* 2005;307:1773–6. PubMed PMID: 15774758.
- Pfendner EG. Next-generation sequencing: comprehensive genetic testing for epidermolysis bullosa. *Br J Dermatol.* 2015;173:638–9. PubMed PMID: 26404574.
- Pfendner EG, Bruckner A, Conget P, Mellerio J, Palisson F, Lucky AW. Basic science of epidermolysis bullosa and diagnostic and molecular characterization: proceedings of the II<sup>nd</sup> International Symposium on Epidermolysis Bullosa, Santiago, Chile, 2005. *Int J Dermatol.* 2007;46:781–94. PubMed PMID: 17651158.
- Pfendner E, Lewis T, Bale S. Exome slice testing for epidermolysis bullosa in a cohort of 260 individuals. *Pediatr Dermatol.* 2017;34:S1. PubMed PMID: 28926126.
- Pfendner E, Uitto J, Fine JD. Epidermolysis bullosa carrier frequencies in the US population. *J Invest Dermatol.* 2001;116:483–4. PubMed PMID: 11231335.
- Pohla-Gubo G, Cepeda-Valdes R, Hintner H. Immunofluorescence mapping for the diagnosis of epidermolysis bullosa. *Dermatol Clin.* 2010;28:201–10. PubMed PMID: 20447482.
- Pope E, Lara-Corrales I, Mellerio J, Martinez A, Schultz G, Burrell R, Goodman L, Coutts P, Wagner J, Allen U, Sibbald G. A consensus approach to wound care in epidermolysis bullosa. *J Am Acad Dermatol.* 2012;67:904–17. PubMed PMID: 22387035.
- Ryan TD, Lucky AW, King EC, Huang G, Towbin JA, Jefferies JL. Ventricular dysfunction and aortic dilation in patients with recessive dystrophic epidermolysis bullosa. *Br J Dermatol.* 2016;174:671–3. PubMed PMID: 26370777.

- Rodari G, Guez S, Manzoni F, Chalouhi KK, Profka E, Bergamaschi S, Salera S, Tadini G, Olivieri FM, Spada A, Giavoli C, Esposito S. Birmingham epidermolysis severity score and vitamin D status are associated with low BMD in children with epidermolysis bullosa. *Osteoporos Int.* 2017;28:1385–92. PubMed PMID: 28012019.
- Sato-Matsumura KC, Yasukawa K, Tomita Y, Shimizu H. Toenail dystrophy with COL7A1 glycine substitution mutations segregates as an autosomal dominant trait in 2 families with dystrophic epidermolysis bullosa. *Arch Dermatol.* 2002;138:269–71. PubMed PMID: 11843659.
- Sawamura D, Goto M, Yasukawa K, Sato-Matsumura K, Nakamura H, Ito K, Nakamura H, Tomita Y, Shimizu H. Genetic studies of 20 Japanese families of dystrophic epidermolysis bullosa. *J Hum Genet.* 2005;50:543–6. PubMed PMID: 16189623.
- Siprashvili Z, Nguyen NT, Gorell ES, Loutit K, Khuu P, Furukawa LK, Lorenz HP, Leung TH, Keene DR, Rieger KE, Khavari P, Lane AT, Tang JY, Marinkovich MP. Safety and wound outcomes following genetically corrected autologous epidermal grafts in patients with recessive dystrophic epidermolysis bullosa. *JAMA.* 2016;316:1808–17. PubMed PMID: 27802546.
- Stehr W, Farrell MK, Lucky AW, Johnson ND, Racadio JM, Azizkhan RG. Non-endoscopic percutaneous gastrostomy placement in children with recessive dystrophic epidermolysis bullosa. *Pediatr Surg Int.* 2008;24:349–54. PubMed PMID: 18094979.
- Tamai K, Murai T, Mayama M, Kon A, Nomura K, Sawamura D, Hanada K, Hashimoto I, Shimizu H, Masunaga T, Nishikawa T, Mitsuhashi Y, Ishida-Yamamoto A, Ikeda S, Ogawa H, McGrath JA, Pulkkinen L, Uitto J. Recurrent COL7A1 mutations in Japanese patients with dystrophic epidermolysis bullosa: positional effects of premature termination codon mutations on clinical severity. Japanese Collaborative Study Group on Epidermolysis Bullosa. *J Invest Dermatol.* 1999;112:991–3. PubMed PMID: 10383751.
- Tamai K, Uitto J. Stem cell therapy for epidermolysis bullosa-does it work? *J Invest Dermatol.* 2016;136:2119–21. PubMed PMID: 27772543.
- Tenedini E, Artuso L, Bernardis I, Artusi V, Percesepe A, De Rosa L, Contin R, Manfredini R, Pellacani G, Giannetti A, Pagani J, De Luca M, Tagliafico E. Amplicon-based next-generation sequencing: an effective approach for the molecular diagnosis of epidermolysis bullosa. *Br J Dermatol.* 2015;173:731–8. PubMed PMID: 25913354.
- Tosti A, Piraccini BM, Scher RK. Isolated nail dystrophy suggestive of dominant dystrophic epidermolysis bullosa. *Pediatr Dermatol.* 2003;20:456–7. PubMed PMID: 14521572.
- Vaccaro M, Moretti G, Guarneri F, Cannavo S, Magaouda L. "Sporadic" dystrophic epidermolysis bullosa: a new dominant or mitis recessive mutation? *Eur J Dermatol.* 2000;10:436–8. PubMed PMID: 10980463.
- Varki R, Sadowski S, Uitto J, Pfindner E. Epidermolysis bullosa. II. Type VII collagen mutations and phenotype-genotype correlations in the dystrophic subtypes. *J Med Genet.* 2007;44:181–92. PubMed PMID: 16971478.
- Wessagowit V, Kim SC, Woong Oh S, McGrath JA. Genotype-phenotype correlation in recessive dystrophic epidermolysis bullosa: when missense doesn't make sense. *J Invest Dermatol.* 2005;124:863–6. PubMed PMID: 15816848.
- Whitlock NV, Ashton GH, Mohammedi R, Mellerio JE, Mathew CG, Abbs SJ, Eady RA, McGrath JA. Comparative mutation detection screening of the type VII collagen gene (COL7A1) using the protein truncation test, fluorescent chemical cleavage of mismatch, and conformation sensitive gel electrophoresis. *J Invest Dermatol.* 1999;113:673–86. PubMed PMID: 10504458.
- Woodley DT, Wang X, Amir M, Hwang B, Remington J, Hou Y, Uitto J, Keene D, Chen M. Intravenously injected recombinant human type VII collagen homes to skin wounds and restores skin integrity of dystrophic epidermolysis bullosa. *J Invest Dermatol.* 2013;133:1910–3. PubMed PMID: 23321924.

- Yenamandra VK, Moss C, Sreenivas V, Khan M, Sivasubbu S, Sharma VK, Sethuraman G. Development of a clinical diagnostic matrix for characterizing inherited epidermolysis bullosa. *Br J Dermatol.* 2017;176:1624–32. PubMed PMID: 27925151.
- Yiasemides E, Trisnowati N, Su J, Dang N, Klingberg S, Marr P, Melbourne W, Tran K, Chow CW, Orchard D, Varigos G, Murrell DF. Clinical heterogeneity in recessive epidermolysis bullosa due to mutations in the keratin 14 gene, KRT14. *Clin Exp Dermatol.* 2008;33:689–97. PubMed PMID: 18713255.
- Yasukawa K, Sawamura D, McMillan JR, Nakamura H, Shimizu H. Dominant and recessive compound heterozygous mutations in epidermolysis bullosa simplex demonstrate the role of the stutter region in keratin intermediate filament assembly. *J Biol Chem.* 2002;277:23670–4. PubMed PMID: 11973334.

## Chapter Notes

### Author Notes

GeneDx [website](#)

Cincinnati Children's Epidermolysis Bullosa Center [website](#)

### Revision History

- 13 September 2018 (ha) Comprehensive update posted live
- 26 February 2015 (me) Comprehensive update posted live
- 4 November 2010 (me) Comprehensive update posted live
- 4 October 2007 (cd) Revision: deletion/duplication analysis available on a clinical basis
- 21 September 2007 (cd) Revision: deletion/duplication analysis no longer available on a clinical basis
- 17 October 2006 (cd) Revision: deletion/duplication analysis available on a clinical basis
- 21 August 2006 (me) Review posted live
- 27 December 2005 (ep) Original submission

## License

GeneReviews® chapters are owned by the University of Washington. Permission is hereby granted to reproduce, distribute, and translate copies of content materials for noncommercial research purposes only, provided that (i) credit for source (<http://www.genereviews.org/>) and copyright (© 1993-2024 University of Washington) are included with each copy; (ii) a link to the original material is provided whenever the material is published elsewhere on the Web; and (iii) reproducers, distributors, and/or translators comply with the [GeneReviews® Copyright Notice and Usage Disclaimer](#). No further modifications are allowed. For clarity, excerpts of GeneReviews chapters for use in lab reports and clinic notes are a permitted use.

For more information, see the [GeneReviews® Copyright Notice and Usage Disclaimer](#).

For questions regarding permissions or whether a specified use is allowed, contact: [admasst@uw.edu](mailto:admasst@uw.edu).